
X-linked hypophosphataemia

CLINICAL REVIEW

QIDI WANG*

University of Oslo

Author contribution: drafting the first version of the manuscript, structure/design, literature search, drafting/reviewing the manuscript and figures, and approval of the submitted version.

Qidi Wang, medical student

The author has completed the ICMJE form and declares no conflicts of interest.

CENNET AKDENIZ*

Department of Endocrinology, Obesity and Preventive Medicine
Oslo University Hospital

Author contribution: drafting the first version of the manuscript, structure/design, literature search, drafting/reviewing the manuscript and figures, and approval of the submitted version.

Cennet Akdeniz, specialist in endocrinology and senior consultant

The author has completed the ICMJE form and declares no conflicts of interest.

ANSGAR HECK

Department of Endocrinology, Obesity and Preventive Medicine
Oslo University Hospital

Author contribution: structure/design, literature search, drafting/reviewing the manuscript and approval of the submitted version.

Ansgar Heck, PhD, specialist in endocrinology and internal medicine, senior consultant and Norwegian representative in the European Reference Network for Rare Endocrine Conditions.

The author has completed the ICMJE form and declares the following conflict of interest: he has received lecture fees from Kyowa Kirin.

MAI BRITT BJØRK

Faculty of Dentistry

University of Oslo

Author contribution: literature search, reviewing the manuscript and approval of the submitted version.

Mai Britt Bjørk, dentist and PhD student

The author has completed the ICMJE form and declares no conflicts of interest.

OLE RASMUS THEISEN

National Resource Centre for Oral Health in Rare Medical Conditions (TAKO Centre)

Lovisenberg Diakonale Hospital

Author contribution: structure/design, literature search, drafting/reviewing the manuscript and approval of the submitted version.

Ole Rasmus Theisen, dentist and project leader

The author has completed the ICMJE form and declares no conflicts of interest.

HEIDI BEATE EGGESBØ

Department of Radiology

Oslo University Hospital

and

University of Oslo

Author contribution: reviewing the manuscript and approval of the submitted version.

Heidi Beate Eggesbø, PhD, specialist in radiology, senior consultant, head of research and professor.

The author has completed the ICMJE form and declares no conflicts of interest.

TORMOD B. KRÜGER

Section of Oral Surgery and Oral Medicine

Institute of Clinical Dentistry

Faculty of Dentistry

University of Oslo

Author contribution: reviewing the manuscript and approval of the submitted version.

Tormod B. Krüger, specialist in oral surgery and oral medicine, associate professor

The author has completed the ICMJE form and declares no conflicts of interest.

JANNE E. RESELAND

Clinical Research Laboratory
and
Department of Biomaterials
Institute of Clinical Dentistry
Faculty of Dentistry
University of Oslo

Author contribution: literature search, reviewing the manuscript and approval of the submitted version.

Janne E. Reseland, biochemist, head of the Clinical Research Laboratory and professor.

The author has completed the ICMJE form and declares no conflicts of interest.

HEGE KAMPEN PIHLSTRØM

Department of Transplantation
Section for Nephrology
Oslo University Hospital

Author contribution: reviewing the manuscript and approval of the submitted version.

Hege Kampen Pihlstrøm, PhD, specialist in internal medicine and nephrology, senior consultant and member of the steering group at the Centre for Precision Medicine in Rare Diseases

The author has completed the ICMJE form and declares no conflicts of interest.

BJØRN OLAV ÅSVOLD

Department of Endocrinology
St Olav's Hospital, Trondheim University Hospital
and

Department of Public Health and Nursing
Norwegian University of Science and Technology (NTNU)

Author contribution: reviewing the manuscript and approval of the submitted version.

Bjørn Olav Åsvold, specialist in internal medicine and endocrinology, senior consultant and professor

The author has completed the ICMJE form and declares no conflicts of interest.

GURI GRIMNES

Department of Endocrinology
University Hospital of North Norway, Tromsø
and

Department of Clinical Medicine
UiT The Arctic University of Norway

Author contribution: reviewing the manuscript and approval of the submitted version.

Guri Grimnes, specialist in internal medicine and endocrinology, senior consultant, professor and board member of the Norwegian Society of Endocrinology

The author has completed the **ICMJE form** and declares no conflicts of interest.

MARIANNE AARDAL GRYTAAS

Department of Medicine
Haukeland University Hospital

Author contribution: reviewing the manuscript and approval of the submitted version.

Marianne Aardal Grytaas, PhD, specialist in internal medicine and endocrinology, senior consultant and researcher.

The author has completed the **ICMJE form** and declares no conflicts of interest.

SILJE HJORT RAFAELSEN

Bergen Hospital Trust
Voss Hospital

and
DIPS

Author contribution: literature search, reviewing the manuscript and approval of the submitted version.

Silje Hjort Rafaelsen, PhD, specialist in internal medicine and digestive diseases, senior consultant and medical advisor

The author has completed the **ICMJE form** and declares no conflicts of interest.

PER M. THORSBY

Hormone Laboratory
Department of Medical Biochemistry
Oslo University Hospital

Author contribution: reviewing the manuscript and approval of the submitted version.

Per M. Thorsby, PhD, specialist in internal medicine and endocrinology, senior consultant, head of research group and associate professor.

The author has completed the **ICMJE form** and declares the following conflicts of interest: he has received consultancy fees from Antidoping Norway and fees from Sanofi. He has had travelling expenses covered by Oslo University Hospital and is managing director of the Nils Norman Research Fund for the Advancement of the Hormone Laboratory.

LENA LANDE WEKRE

TRS National Resource Centre for Rare Disorders

Sunnaas Rehabilitation Hospital

Author contribution: structure/design, literature search, drafting/reviewing the manuscript and approval of the submitted version.

Lena Lande Wekre, PhD, senior consultant and representative in the steering group for ERN Bond – European Reference Network for Rare Bone Disorders.

The author has completed the ICMJE form and declares the following conflict of interest: she is an unpaid steering group member in a global trial by Mereo/Ultragenyx.

TRINE E. FINNES

trine.finnes@sykehuset-innlandet.no

Department of Endocrinology, Obesity and Preventive Medicine

Oslo University Hospital

and

Innlandet Hospital Trust

Author contribution: concept, structure/design, literature search, drafting/reviewing the manuscript and approval of the submitted version.

Trine E. Finnes, PhD, specialist in internal medicine and endocrinology, project manager and senior consultant. She is the principal investigator for the Norwegian part of the International X-Linked Hypophosphataemia (XLH) Registry (NCT03193476) and chair of the Norwegian Society of Endocrinology.

The author has completed the ICMJE form and declares the following conflict of interest: she has received lecture fees from Kyowa Kirin (paid to her employer).

* Qidi Wang and Cennet Akdeniz have contributed equally to this article.

X-linked hypophosphataemia is a rare genetic disorder that causes renal phosphate wasting, impaired mineralisation of teeth and bones, skeletal deformities and limited mobility, all of which significantly impact on health and quality of life. This clinical review examines the recommendations for diagnosing, treating and monitoring adults with the condition.

X-linked hypophosphataemia (XLH) is a rare genetic disorder in which renal phosphate wasting leads to rickets in children and osteomalacia in adults. The condition causes skeletal deformities, reduced mobility, dental complications,

hyperparathyroidism, nephrocalcinosis and impaired kidney function (1), and significantly impacts on health, employment and quality of life (2). Patients are monitored by endocrinologists and nephrologists, as well as primary care providers and specialised orthopaedic units. Most children receive specialist follow-up until age 18, but there are no standardised recommendations for adult care in Norway. This clinical review summarises the diagnosis, treatment and follow-up of patients with XLH, based on recent literature and clinical experience.

Epidemiology and pathogenesis

XLH is caused by variants in the *phosphate-regulating endopeptidase, X-linked (PHEX) gene*, and is an inherited X-linked dominant condition (3). The prevalence is reported to be 1–9 per 100,000 (4). An ongoing registry study (5) estimates that 150–200 individuals in Norway have the condition, which is higher than previous estimates (6). Approximately 30 % of cases are due to de novo mutations (7). The pathogenic gene variants lead to an increased concentration of fibroblast growth factor 23 (FGF23), which reduces phosphate reabsorption in the kidneys, resulting in chronic hypophosphataemia (Figure 1).

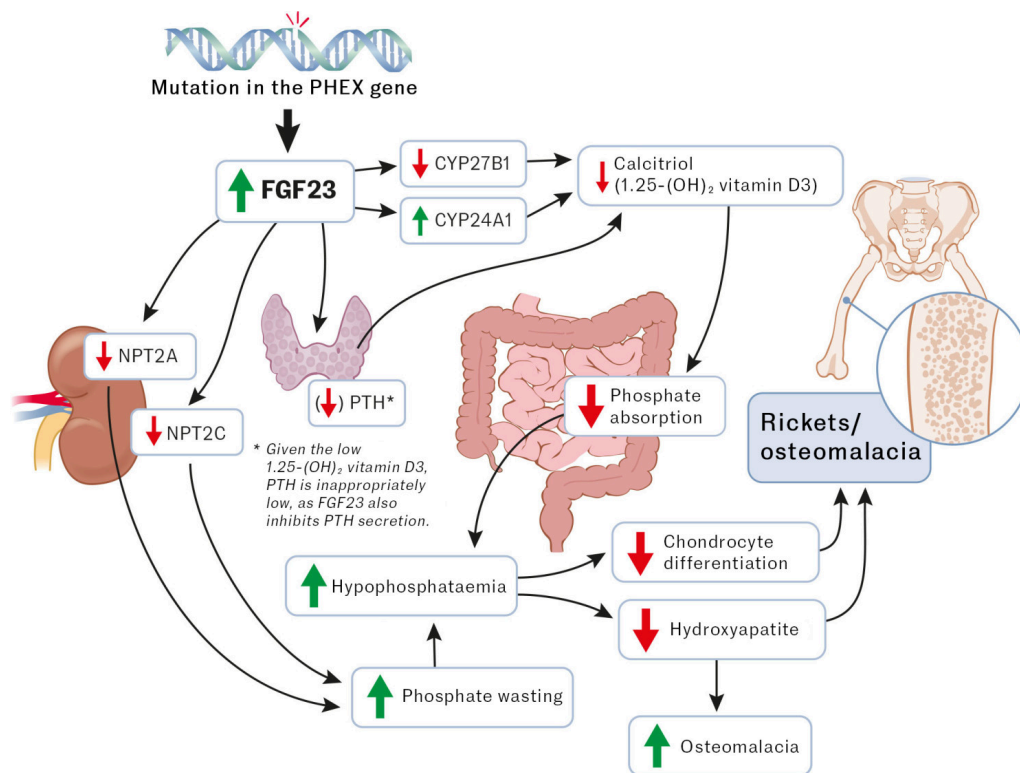

Figure 1 Pathogenesis of X-linked hypophosphatemia: mutations in the *PHEX* gene lead to elevated FGF23. This results in the downregulation of sodium/phosphate cotransporters (NPT2A and NPT2C) in the renal tubules, causing increased excretion of sodium phosphate in the urine and hypophosphataemia. FGF23 inhibits 1 α -hydroxylase (CYP27B1), reducing the synthesis of 1,25-(OH)₂ vitamin D while simultaneously increasing 24-hydroxylase activity (CYP27A1). This leads to reduced phosphate absorption from the intestine. A low level of 1,25-(OH)₂ vitamin D does not necessarily cause hyperparathyroidism, as FGF23 also inhibits PTH secretion (8).

Hypophosphataemia and low 1.25-(OH)₂ vitamin D levels impair the formation of hydroxyapatite crystals, leading to apoptosis of hypertrophic chondrocytes and, consequently, rickets and osteomalacia.

An elevated level of FGF23 also reduces the synthesis of active vitamin D (1.25-(OH)₂ vitamin D). Phosphate wasting and reduced levels of 1.25-(OH)₂ vitamin D lead to the development of rickets with misalignment in the lower limbs, such as genu valgum, insufficient mineralisation of the teeth and disproportionate short stature (6, 8).

Clinical findings

People with XLH typically develop symptoms in the first or second year of life, while in milder phenotypes, symptoms tend to appear later in life (Figure 2). The symptom burden is relatively similar for men and women (9). In children, the first symptoms include delayed motor development and reduced growth (7). Dental complications due to reduced dentin mineralisation appear in childhood (10). In adults, rickets and lack of skeletal development lead to short stature and lower limb deformities. Muscle and joint pain, as well as enthesopathies (tendon insertion pain), are common. If left untreated, osteomalacia can also occur, which can lead to insufficiency fractures, axial changes and early osteoarthritis in the spine, hips and knees (11, 12). Poor dental health with enamel damage and dental abscesses is widespread and reduces quality of life (11, 12). A study from the United States found that three out of four untreated adults had experienced five or more spontaneous dental abscesses (13). Life expectancy is approximately eight years less than that of the general population (8, 14).

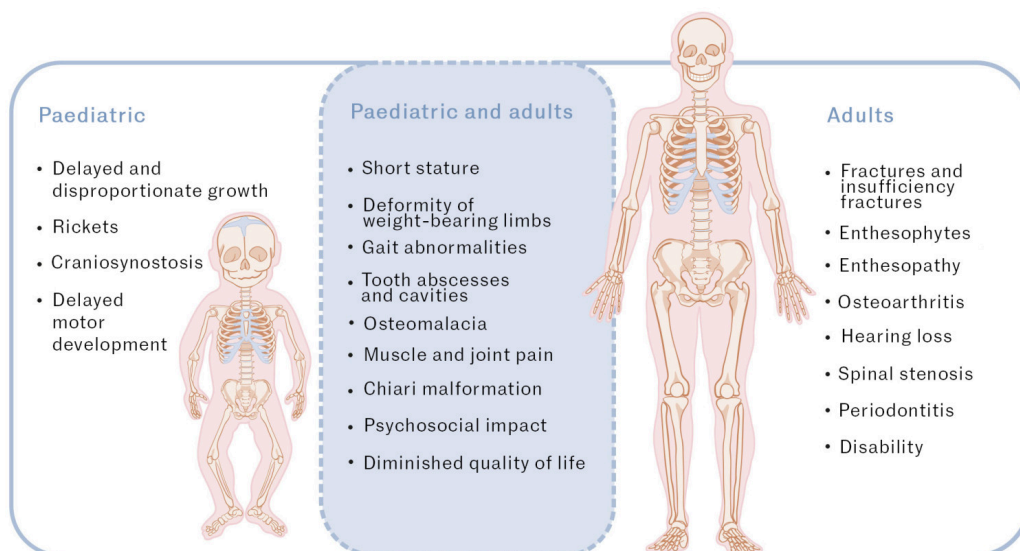

Figure 2 Clinical manifestations of X-linked hypophosphatemia (8)

Diagnosis

Most cases are diagnosed in childhood following the onset of symptoms. An overall assessment must be made of initial laboratory findings. Findings that support the diagnosis include hypophosphataemia and elevated phosphate excretion in the urine. Renal phosphate wasting is calculated based on the ratio between the renal tubular maximum reabsorption rate of phosphate and the glomerular filtration rate (TmP/GFR). Elevated serum alkaline phosphatase levels raise suspicion of rickets, while high FGF23 levels suggest PHEX mutations as the underlying cause [\(15, 16\)](#). FGF23 analysis is not routine but can be performed at the Hormone Laboratory at Oslo University Hospital. FGF23 levels are not necessarily elevated but inadequately suppressed relative to phosphate levels. 1.25-(OH)₂ vitamin D is reduced in untreated patients, and PTH is usually in the upper normal range [\(17\)](#). Genetic testing is recommended to confirm the diagnosis [\(9\)](#) but is not necessary with typical biochemical findings in the patient and their family members. De novo mutations and somatic mosaics can complicate a genetic investigation [\(9\)](#).

Treatment

The goal of treatment is to limit the development of rickets and osteomalacia [\(7\)](#). Conventional treatment is primarily recommended for children who are still growing and adults with pronounced symptoms, and includes phosphate and active vitamin D supplementation. Early treatment prevents severe lower limb deformities and enables better functional levels. The need for frequent dosing of phosphate and the strong aftertaste of the medication can reduce adherence [\(7\)](#).

Phosphate supplementation and active vitamin D increase calcium excretion in the urine, which increases the risk of nephrocalcinosis. This side effect has been reported in 30–70 % of patients [\(6\)](#). It appears to be reversible, as nephrocalcinosis is more commonly seen in children who are regularly treated with phosphate and active vitamin D, compared to adults who receive less frequent treatment [\(18\)](#). Monitoring PTH and calcium levels is important for limiting calciuria. Treatment with hydrochlorothiazide can, if necessary, reduce calciuria in XLH.

Prolonged elevated FGF23 levels and phosphate supplementation without the addition of active vitamin D can lead to secondary hyperparathyroidism, which exacerbates phosphaturia. Conversely, excessive supplementation of active vitamin D and/or insufficient oral phosphate intake can induce hypoparathyroidism, which inhibits bone turnover and delays the healing of osteomalacia. The goal is to maintain normal PTH levels. Secondary and tertiary hyperparathyroidism are observed in up to 80 % of adults with XLH

(19). Despite close monitoring, some patients develop impaired kidney function. Not all the mechanisms are known, but conventional treatment is believed to be a contributing factor (7).

An alternative to conventional treatment is burosumab, a monoclonal antibody that neutralises FGF23. This medication can normalise phosphate levels and promote growth (20). In 2018, the European Medicines Agency granted a conditional marketing authorisation for burosumab for the treatment of adolescents and children aged ≥ 1 year, as well as adults with radiographic evidence of osteomalacia (21). In Norway, the treatment is available for children (1–18 years) with insufficient response to conventional treatment (22). Whether burosumab can improve long-term quality of life by reducing the need for complex surgical procedures, such as valgus deformity corrections, is not clear (23). Norway is participating in a large international registry study of the long-term effects of burosumab (5).

Follow-up and long-term treatment

Even with treatment, persistent symptoms and complications are common, highlighting the need for regular multidisciplinary follow-up to ensure effective management (7). According to international recommendations, adults should have 1–2 check-ups per year with a specialist who is knowledgeable about and interested in the condition, typically an endocrinologist or nephrologist (7). Functional testing, such as the six-minute walk test, is recommended to assess functional capacity and treatment efficacy. Recommended blood tests include 25(OH)D, alkaline phosphatase, calcium, phosphate, PTH, creatinine and eGFR. Additionally, calcium, phosphate and creatinine levels in urine should be measured. Patients taking burosumab require more frequent monitoring of phosphate levels. In cases of hypertension, an echocardiogram is recommended to assess for myocardial hypertrophy (7). Renal ultrasound is advised for detecting nephrocalcinosis. If pain or suspected insufficiency fractures occur, imaging diagnostics should be performed.

Routine dental examinations are recommended twice a year, along with comprehensive jaw assessments using panoramic X-rays every two years. Spontaneous dental abscesses can be difficult to detect in their early stages, as they are not preceded by cavities, and MRI may improve diagnostics (24). Patients with XLH can be referred to the National Resource Centre for Oral Health in Rare Medical Conditions (TAKO Centre) for evaluation.

Patients may also require follow-up with a physiotherapist and a specialist in orthopaedics and/or physical medicine and rehabilitation (7).

Recommendations for the diagnosis and follow-up of XLH published in 2019 (7) have not been implemented in Norway. Our impression is that paediatric care at university hospitals is in line with these recommendations, while adult follow-up seems inconsistent. Standardising follow-up could ensure optimal treatment regardless of where in the country patients live. Adapting the recommendations to the patient population in Norway requires a thorough understanding of the actual disease burden. Along with a focus on up-to-date,

personalised treatment, guidelines could help improve quality of life (23). Factors such as disability benefits and routine dental check-ups impact on perceived and actual morbidity, thereby affecting healthcare needs. A Norwegian cross-sectional study is currently examining morbidity and quality of life among adults with XLH.

Based on clinical experience, our impression is that the gap between international recommendations and current clinical practice can be bridged with moderate but systematic measures. A checklist for annual check-ups, including dental follow-up and renal ultrasound, would be a good start.

The article has been peer-reviewed.

REFERENCES

1. Ariceta G, Beck-Nielsen SS, Boot AM et al. The International X-Linked Hypophosphatemia (XLH) Registry: first interim analysis of baseline demographic, genetic and clinical data. *Orphanet J Rare Dis* 2023; 18: 304. [PubMed][CrossRef]
2. Skrinar A, Dvorak-Ewell M, Evins A et al. The Lifelong Impact of X-Linked Hypophosphatemia: Results From a Burden of Disease Survey. *J Endocr Soc* 2019; 3: 1321–34. [PubMed][CrossRef]
3. Clinkenbeard EL, White KE. Heritable and acquired disorders of phosphate metabolism: Etiologies involving FGF23 and current therapeutics. *Bone* 2017; 102: 31–9. [PubMed][CrossRef]
4. Orphanet. X-linked hypophosphatemia. <https://www.orpha.net/en/disease/detail/89936> Accessed 6.8.2024.
5. Brandi ML, Ariceta G, Beck-Nielsen SS et al. Post-authorisation safety study of burosumab use in paediatric, adolescent and adult patients with X-linked hypophosphataemia: rationale and description. *Ther Adv Chronic Dis* 2022; 13. doi: 10.1177/20406223221117471. [PubMed][CrossRef]
6. Rafaelsen S, Johansson S, Ræder H et al. Hereditary hypophosphatemia in Norway: a retrospective population-based study of genotypes, phenotypes, and treatment complications. *Eur J Endocrinol* 2016; 174: 125–36. [PubMed][CrossRef]
7. Haffner D, Emma F, Eastwood DM et al. Clinical practice recommendations for the diagnosis and management of X-linked hypophosphataemia. *Nat Rev Nephrol* 2019; 15: 435–55. [PubMed][CrossRef]
8. Beck-Nielsen SS, Mughal Z, Haffner D et al. FGF23 and its role in X-linked hypophosphatemia-related morbidity. *Orphanet J Rare Dis* 2019; 14: 58. [PubMed][CrossRef]

9. Laurent MR, Harvengt P, Mortier GR et al. X-Linked Hypophosphatemia. <https://www.ncbi.nlm.nih.gov/books/NBK83985/> Accessed 20.11.2024.
10. Chaussain-Miller C, Sinding C, Septier D et al. Dentin structure in familial hypophosphatemic rickets: benefits of vitamin D and phosphate treatment. *Oral Dis* 2007; 13: 482–9. [PubMed][CrossRef]
11. Beck-Nielsen SS, Brusgaard K, Rasmussen LM et al. Phenotype presentation of hypophosphatemic rickets in adults. *Calcif Tissue Int* 2010; 87: 108–19. [PubMed][CrossRef]
12. Che H, Roux C, Etcheto A et al. Impaired quality of life in adults with X-linked hypophosphatemia and skeletal symptoms. *Eur J Endocrinol* 2016; 174: 325–33. [PubMed][CrossRef]
13. Connor J, Olear EA, Insogna KL et al. Conventional Therapy in Adults With X-Linked Hypophosphatemia: Effects on Enthesopathy and Dental Disease. *J Clin Endocrinol Metab* 2015; 100: 3625–32. [PubMed][CrossRef]
14. Yanes MIL, Diaz-Curiel M, Peris P et al. Health-related quality of life of X-linked hypophosphatemia in Spain. *Orphanet J Rare Dis* 2022; 17: 298. [PubMed][CrossRef]
15. Carpenter TO, Imel EA, Holm IA et al. A clinician's guide to X-linked hypophosphatemia. *J Bone Miner Res* 2011; 26: 1381–8. [PubMed][CrossRef]
16. Linglart A, Bioso-Duplan M, Briot K et al. Therapeutic management of hypophosphatemic rickets from infancy to adulthood. *Endocr Connect* 2014; 3: R13–30. [PubMed][CrossRef]
17. Bacchetta J, Sea JL, Chun RF et al. Fibroblast growth factor 23 inhibits extrarenal synthesis of 1,25-dihydroxyvitamin D in human monocytes. *J Bone Miner Res* 2013; 28: 46–55. [PubMed][CrossRef]
18. Portale AA, Ward L, Dahir K et al. Nephrocalcinosis and kidney function in children and adults with X-linked hypophosphatemia: baseline results from a large longitudinal study. *J Bone Miner Res* 2024; 39: 1493–502. [PubMed][CrossRef]
19. Lecoq AL, Chaumet-Riffaud P, Blanchard A et al. Hyperparathyroidism in Patients With X-Linked Hypophosphatemia. *J Bone Miner Res* 2020; 35: 1263–73. [PubMed][CrossRef]
20. AXLES 1 Investigators. A Randomized, Double-Blind, Placebo-Controlled, Phase 3 Trial Evaluating the Efficacy of Burosumab, an Anti-FGF23 Antibody, in Adults With X-Linked Hypophosphatemia: Week 24 Primary Analysis. *J Bone Miner Res* 2018; 33: 1383–93. [PubMed][CrossRef]
21. European Medicines Agency's (EMA). New medicine for rare bone disease 2017. <https://www.ema.europa.eu/en/news/new-medicine-rare-bone-disease> Accessed 1.8.2024.

22. Nye metoder. Beslutningsforum for nye metoder. Innkalling og saksdokumenter.

<https://www.nyemetoder.no/4af62e/siteassets/documents/beslutninger/beslutningsforum-13122021---offentlige-sakspapirer.pdf> Accessed 1.8.2024.

23. Briot K, Portale AA, Brandi ML et al. Burosumab treatment in adults with X-linked hypophosphataemia: 96-week patient-reported outcomes and ambulatory function from a randomised phase 3 trial and open-label extension. *RMD Open* 2021; 7. doi: 10.1136/rmdopen-2021-001714. [PubMed][CrossRef]

24. Bjørk MB, Bleka Ø, Kvaal SI et al. MRI segmentation of tooth tissue in age prediction of sub-adults - a new method for combining data from the 1st, 2nd, and 3rd molars. *Int J Legal Med* 2024; 138: 939–49. [PubMed][CrossRef]

Publisert: 28. February 2025. Tidsskr Nor Legeforen. DOI: 10.4045/tidsskr.24.0476

Received 8.9.2024, first revision submitted 22.11.2024, accepted 14.12.2024.

Published under open access CC BY-ND. Downloaded from tidsskriftet.no 2 July 2026.